

Illustration

*Corresponding author

Srinivasan Sattiraju, MD
 Division of Cardiology
 Carle Heart and Vascular Institute
 Carle Hospital
 611 West Park Street
 Urbana, IL 61802, USA
 Tel. 217 904 7000
 Fax: 217 904 7742
 E-mail: srinivasan.sattiraju@carle.com

Volume 2 : Issue 4

Article Ref. #: 1000HROJ2120

Article History

Received: October 19th, 2015

Accepted: October 27th, 2015

Published: October 28th, 2015

Citation

Sattiraju S, Farasat M, Rabidya V, Mehta S. An educational and illustrative case report of late complications following repair of tetralogy of fallot [videos]. *Heart Res Open J.* 2015; 2(4): 115-117. doi: [10.17140/HROJ-2-120](https://doi.org/10.17140/HROJ-2-120)

Copyright

©2015 Sattiraju S. This is an open access article distributed under the Creative Commons Attribution 4.0 International License (CC BY 4.0), which permits unrestricted use, distribution, and reproduction in any medium, provided the original work is properly cited.

An Educational and Illustrative Case Report of Late Complications Following Repair of Tetralogy of Fallot

Srinivasan Sattiraju*, Morteza Farasat, Vimal Rabidya and Sanjay Mehta

Division of Cardiology, Heart and Vascular Institute, Carle Foundation Hospital, IL, USA

ABBREVIATIONS: TOF: Tetralogy of Fallot; RVOT: Right Ventricular Outflow Tract; LV: Left Ventricle; RV: Right Ventricle; IAS: Interatrial septum; IVS: Interventricular septum; PV: Pulmonary Valve; PR: Pulmonary Regurgitation; PA: Pulmonary Artery; PI: Pulmonary Inflow (on Doppler); LA: Left Atrium; RA: Right Atrium.

Severe Pulmonary Regurgitation (PR) and its impact on the Right Ventricle (RV) are recognized late complications of repaired cases of Tetralogy of Fallot (TOF). Relief of Right Ventricular Outflow Tract (RVOT) obstruction by transannular patching or infundibulectomy resulted in obligate pulmonary regurgitation in early surgical era. We present classic echocardiographic findings of severe pulmonary regurgitation and right ventricular enlargement in *an adult patient* aged 50 years who underwent a surgical correction of TOF *when he was 10 years old*. The chronic severe pulmonary regurgitation made its impact with severe enlargement of right ventricle with associated systolic dysfunction.

The Electrocardiography (EKG) shows a right bundle branch block with a very wide QRS duration of 198 ms underscoring the right ventricular cardiomyopathy.

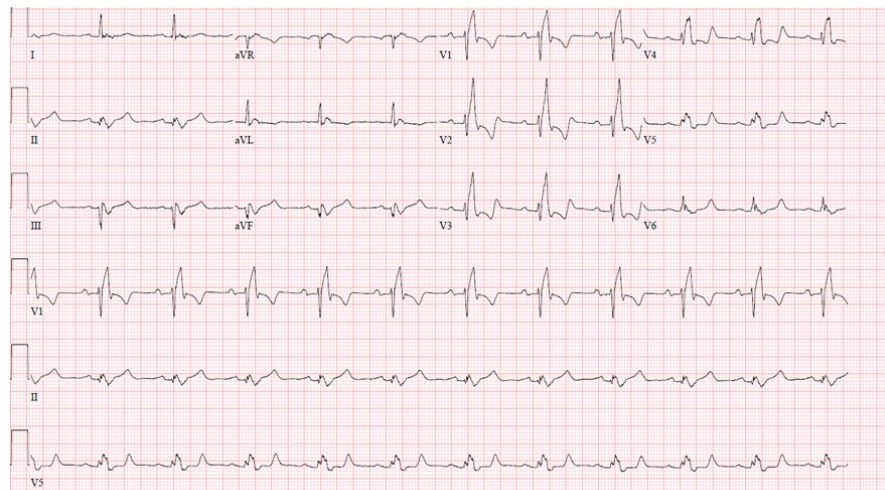

Image 1A, Video 1: Severe enlargement of right ventricular outflow tract (measuring 6.2 cm) is noted.

Image 1B, Video 2: is remarkable for massive enlargement and hypokinesis of right ventricle with septal flattening secondary to volume overload due to severe pulmonary regurgitation. Also noted is severely enlarged Right Atrium (RA). The Interatrial septum (IAS) bows to left due to higher right atrial pressure.

Image 1C, Video 3: Shown is the color comparison view of Pulmonary Valve (PV) (image is in diastole). Torrential pulmonary regurgitation is noted.

Image 1D: A continuous Doppler interrogation across the pulmonary valve shows the classic sine wave pattern of inflow and regurgitation across pulmonary valve with steep deceleration of pulmonary regurgitant waveform, characteristic of severe pulmonary regurgitation.

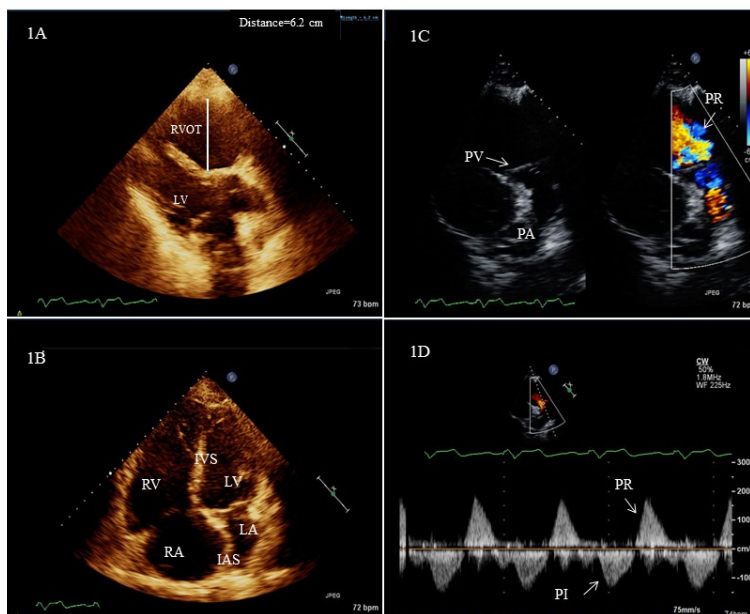

Note: To best view

1. Kindly open the pdf file in Adobe Reader XI version.
2. Please save the pdf file in your local computer.
3. To watch the video kindly install the latest adobe flash player. Click here to download: <http://get.adobe.com/flashplayer/otherversions/>



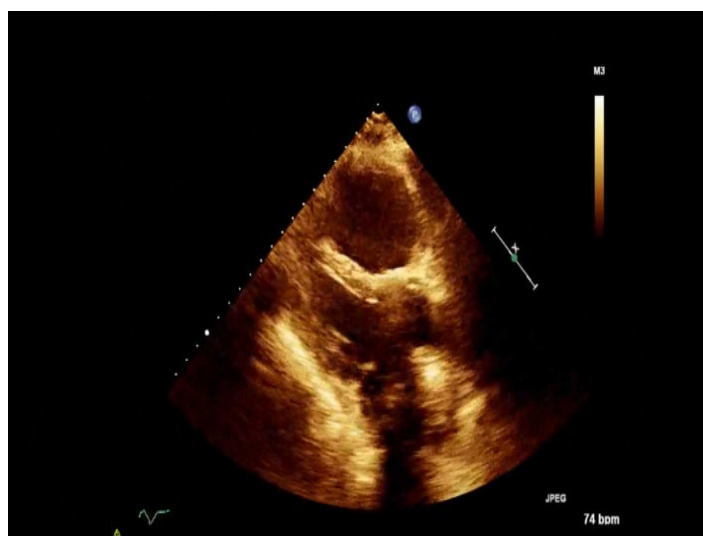

Video 1



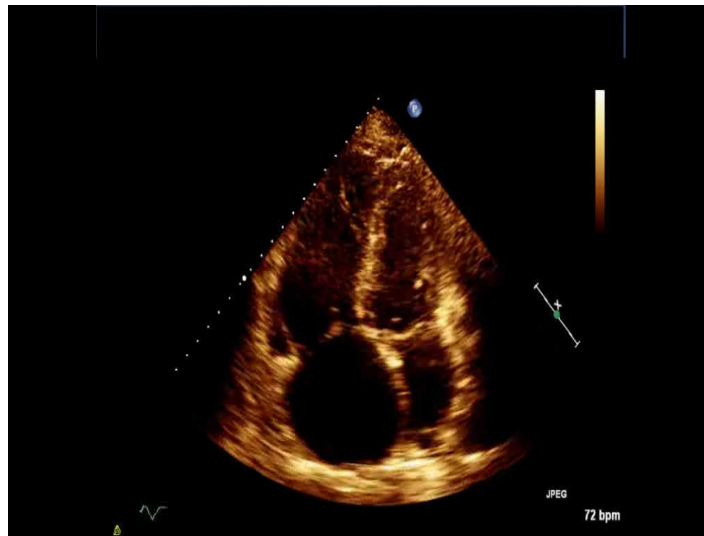

Video 2



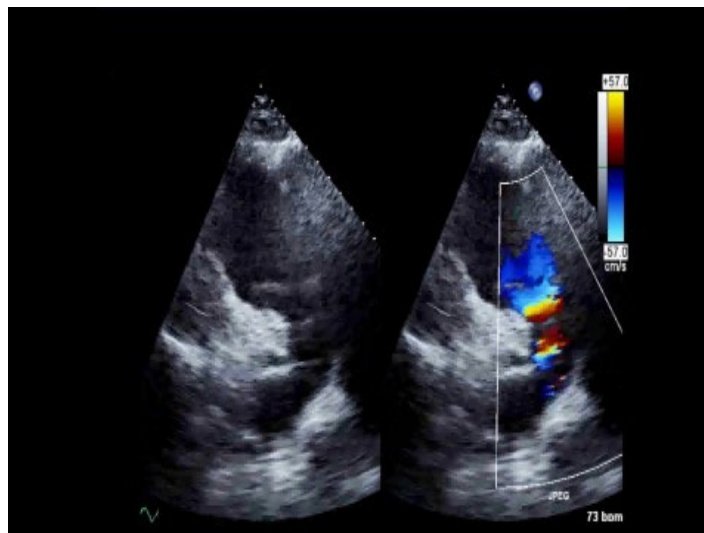

Video 3

CONFLICTS OF INTEREST

The authors declare that they have no conflicts of interest.

CONSENT

The patient has provided written permission for publication of the case detail.

ACKNOWLEDGEMENT

The authors thank Amanda McCord for her expertise in obtaining echocardiographic images that made this manuscript possible.