

## Case Report

# A Retroperitoneal Hematoma in an Anticoagulated Patient

Rajasekar R, MBBS<sup>1\*</sup>; Yashiha D, MD<sup>1</sup>; Rampradeep D, MBBS<sup>1</sup>; Ajay Dev B, MBBS<sup>1</sup>; Nandakumar R, MD<sup>1</sup>; Aishwarya V. Athani, MBBS<sup>2</sup>

<sup>1</sup>Department of Internal Medicine, SRM Medical College Hospital and Research Centre, Kanchipuram 603 211, Tamil Nadu, India

<sup>2</sup>Department of Radio Diagnosis, SRM University, Chengalpattu 603 203, Tamil Nadu, India

\*Corresponding author

**Rajasekar R, MBBS**

Resident, Department of Internal Medicine, SRM Medical College Hospital and Research Centre, Kanchipuram 603 211, Tamil Nadu, India;

E-mail: [rajasekar346@gmail.com](mailto:rajasekar346@gmail.com)

### Article information

**Received:** October 1<sup>st</sup>, 2022; **Revised:** November 4<sup>th</sup>, 2022; **Accepted:** November 14<sup>th</sup>, 2022; **Published:** November 22<sup>nd</sup>, 2022

### Cite this article

Rajasekar R, Yashiha D, Rampradeep D, Ajay Dev B, Nandakumar R, Athani AV. A retroperitoneal hematoma in an anticoagulated patient. *Intern Med Open J.* 2022; 6(1): 6-8. doi: [10.17140/IMOJ-6-120](https://doi.org/10.17140/IMOJ-6-120)

### ABSTRACT

#### Aim

Spontaneous retroperitoneal haemorrhage (SRH), a potentially fatal complication with an atypical presentation, is caused by anticoagulants. The present body of literature does not offer much guidance for diagnosing and treating these situations. This case report's major goal is to give a general review of the condition's clinical presentation and anticoagulant therapy in relation to spontaneous retroperitoneal haemorrhage.

#### Case report

In this case report, we have covered an instance of retroperitoneal bleeding brought on by anticoagulants. Due to abdominal pain, a computed tomography (CT) scan of the abdomen was performed on the patient, who was using an anticoagulant, and it diagnosed a retroperitoneal hematoma.

#### Conclusion

Spontaneous retroperitoneal bleeding is an uncommon occurrence. When patients taking anticoagulant medications appear with stomach pain and distension, retroperitoneal haemorrhage should always be considered a possibility. With this presentation, this is one such instance. An early diagnosis will aid in the proper treatment of the patient.

#### Keywords

Spontaneous retroperitoneal haemorrhage (SRH); Anticoagulant; Abdominal aortic aneurysm.

### INTRODUCTION

A hematoma known as spontaneous retroperitoneal haemorrhage (SRH) is unrelated to invasive procedures, surgery, trauma, or abdominal aortic aneurysm.<sup>1</sup> It is a rare complication in people receiving hemodialysis, anticoagulant medications, or who have bleeding disorders. It is one of the most serious and potentially fatal side effects of anticoagulant medication.<sup>2</sup> It has been calculated that the risk of bleeding with unfractionated heparin therapy is two to five times higher than that with Warfarin.<sup>3</sup>

### CASE REPORT

A 57-year-old-man arrived at the emergency room (ER) complaining of a fever, dark-colored faeces, generalized tiredness, and profuse sweating for the prior three-days. The patient previously complained of a stomachache on the left side that would get worse while leaning over or coughing and go away with rest. There was

no other notable history. He was currently taking oral anticoagulants in addition to having previously undergone surgery to replace his mitral valve. The patient has no history of recent trauma. international normalized ratio (INR) 2.01 was the most recent value, which was within advised range. Both the heart rate and blood pressure remained stable at 108 beats per minute and 130/90 mm Hg, respectively. When examined clinically, the patient displayed pallor. A systemic examination identified discomfort in the left lumbar and hypochondrium areas. A click was heard in the mitral region during a cardiovascular (CVS) check. Other systemic analyses were not really noteworthy. Routine tests and an abdominal ultrasonography (USG) indicated anaemia and a mildly dilated small bowel loop measuring 7.3 cm. A significant heterodyne retroperitoneal lesion with surrounding fat stranding and fluid was visible on the abdomen on computed tomography (CT).

On the left psoas muscle, further CT contrast revealed a

**Figure 1.** Contrast-enhanced CT showing Hematoma Involving the Left Iliopsoas Compartment with Surrounding Fat Stranding and Free Fluid in Posterior Pararenal Space



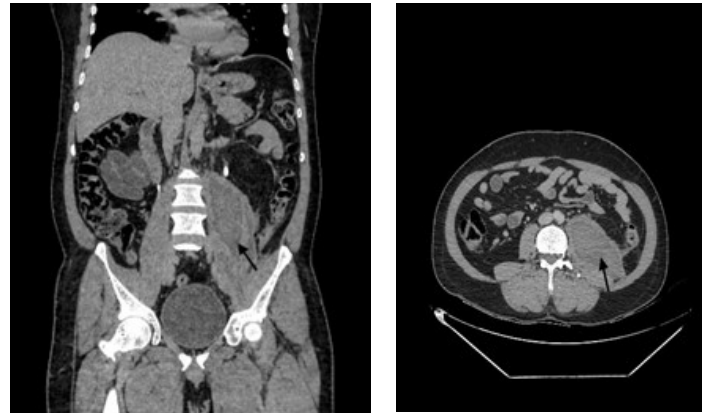

positive haematocrit sign. Hetero-dense lesion with fluid tracking along the left lateral conal fascia and left paracolic gutter, measuring 6.8×7×18.4 cm. Pigtail catheterization was used to manage the patient, and new frozen plasma and a blood transfusion were administered. Repeat CTs were performed on successive days, and they showed a shrinking hematoma. The patient was discharged because his symptoms had improved. Despite its ambiguous presentation, it is essential to get a diagnosis right away in order to reverse the anticoagulation and stop future bleeding.

## DISCUSSION

According to reports, between 0.6 to 6.6% of patients receiving therapeutic anticoagulation develop retroperitoneal hematomas.<sup>4-6</sup> Heparin with low molecular weight, unfractionated heparin, and warfarin have all been linked. For heart issues or venous thromboembolism (including deep vein thrombosis and pulmonary embolism), the majority of patients receive anticoagulant treatment (prosthetic valves and atrial fibrillation (AF)). Anticoagulant-taking individuals are at risk for substantial bleeding if they have anaemia, severe renal disease, are under 75-years-old, have experienced previous bleeding, or have high blood pressure. Patients with end-stage renal disease (ESRD) are more likely to experience hemorrhagic consequences,<sup>7</sup> mostly because of platelet dysfunction, anaemia, and low levels of vitamin K. Patients using warfarin have a higher risk of major bleeding if their INR is below 3, especially the elderly.<sup>8</sup> A multispecialty approach is necessary to manage warfarin-related bleeding because it depends on a number of factors, including the patient's hemodynamic instability, the significance of the bleeding, the supratherapeutic INR value, and the potential for a thrombotic event after reversing anticoagulation. Patients report experiencing hip or lower abdomen pain that radiates to their groin or anterior thigh compartment. Bleeding into the psoas muscle causes spasticity and hip flexion, and as it worsens, bruising on the side or thigh may appear. Reduced quadriceps strength, lack of knee jerk, and paraesthesia in the region of cutaneous supply are all effects of femoral nerve compression. The preferred investigation is a CT scan,<sup>9</sup> but ultrasonography is a quicker diagnostic technique. Delay in diagnosis may be fatal since major haemorrhage may follow. A localised ureteric blockage from the hematoma may

result in acute renal failure or femoral nerve compression.<sup>10</sup> Other than stopping anticoagulants and giving vitamin K to individuals with life-threatening bleeding, quick reversal medications such prothrombin complex concentrates (PCCs) or fresh frozen plasma (FFP) should be given.<sup>11</sup>

## CONCLUSION

Patients who appear with abdominal pain, hypotension, and low haemoglobin levels while on anticoagulant therapy should be evaluated for spontaneous retroperitoneal haemorrhage as a differential diagnosis. Despite the hazy appearance, early diagnosis is essential for the right course of action and to stop the condition from getting worse. Anticoagulant-induced bleeding should only be managed carefully.

## CONSENT

The authors certify that appropriate patient consent was obtained.

## CONFLICT OF INTEREST

No potential conflict of interest related to this article was reported.

## REFERENCES

1. Sunga KL, Bellolio MF, Gilmore RM, Cabrera D. Spontaneous retroperitoneal hematoma: Etiology, characteristics, management, and outcome. *J Emerg Med.* 2012; 43(2): e157-e161. doi: [10.1016/j.jemermed.2011.06.006](https://doi.org/10.1016/j.jemermed.2011.06.006)
2. Bhasin HK, Dana CL. Spontaneous retroperitoneal hemorrhage in chronically hemodialyzed patients. *Nephron.* 1978; 22: 322-327. doi: [10.1159/000181470](https://doi.org/10.1159/000181470)
3. Kalinowski EA, Trerotola SO. Postcatheterization retroperitoneal hematoma due to spontaneous lumbar arterial hemorrhage. *Cardiovasc Intervent Radiol.* 1998; 21: 337-339. doi: [10.1007/s002709900272](https://doi.org/10.1007/s002709900272)

4. Palleja XE, Domingo P, Fontcuberta J, Felez J. Spontaneous retroperitoneal hemorrhage during oral anticoagulant therapy. *Arch Intern Med.* 1985; 145: 1531-1534. doi: [10.1001/archinte.1985.00360080213039](https://doi.org/10.1001/archinte.1985.00360080213039)
5. Mant MJ, O'Brien BD, Thong KL, et al. Haemorrhagic complications of heparin therapy. *Lancet.* 1977; 1: 1133-1135. doi: [10.1016/s0140-6736\(77\)92388-1](https://doi.org/10.1016/s0140-6736(77)92388-1)
6. Forfar JC. A 7-year analysis of haemorrhage in patients on long-term anticoagulant treatment. *Br Heart J.* 1979; 42: 128-132. doi: [10.1136/hrt.42.2.128](https://doi.org/10.1136/hrt.42.2.128)
7. Chan KE, Lazarus JM, Thadhani R, Hakim RM. Anticoagulant and antiplatelet usage associates with mortality among hemodialysis patients. *J Am Soc Nephrol.* 2009; 20(4): 872-881. doi: [10.1681/ASN.2008080824](https://doi.org/10.1681/ASN.2008080824)
8. Ohgushi A, Ohtani T, Nakayama N, et al. Risk of major bleeding at different PT-INR ranges in elderly Japanese patients with non-valvular atrial fibrillation receiving warfarin: A nested case-control study. *J Pharm Health Care Sci.* 2016; 2: 2. doi: [10.1186/s40780-015-0036-1](https://doi.org/10.1186/s40780-015-0036-1)
9. Simeone JF, Robinson F, Rothman SLG, Jaffe C. Computerised tomographic demonstration of a retroperitoneal haematoma causing femoral neuropathy: Report of two cases. *J Neurosurg.* 1977; 47: 946-948. doi: [10.3171/jns.1977.47.6.0946](https://doi.org/10.3171/jns.1977.47.6.0946)
10. Butterfield WC, Neviasser RJ, Roberts MP. Femoral neuropathy and anticoagulants. *Ann Surg.* 1972; 176: 58-61. doi: [10.1097/0000658-197207000-00012](https://doi.org/10.1097/0000658-197207000-00012)
11. Tran HA, Chunilal SD, Harper PL, et al. An update of consensus guidelines for warfarin reversal. *Med J Aust.* 2013; 198(4): 198-199. doi: [10.5694/mja12.10614](https://doi.org/10.5694/mja12.10614)